

Off-label topical Minoxidil monotherapy successfully used on eyebrow Alopecia areata plaque

Felipe Tavares Rodríguez

Sir.

Alopecia areata (AA) is a sudden burst of hair loss on the scalp and other hair-bearing, its etiology is related to a mononuclear cell and an INF-y drove TCD8 autoimmune infiltration among bulb of the diseased hair follicles^{1,2}. Current treatment modalities available are only able to manage the disease, often with unsatisfactory results, treatment consists of topical, intralesional or oral corticotroph^{2,3}. Topical Minoxidil is a well known used drug for male and female androgenetic alopecia, which mechanism of action is incompleted described. It does not make part of the standard treatment in AA and it's effectiveness is not a consensus, reported case-by-case, effectiveness is improved by the combination of therapies use, rarely in monotherapy^{2,3,4}. Moreover, according to Rai, 2017⁵ topical Minoxidil use under childhood has been related to induce hypertrichosis as a possible side effect. Despite this, we described a case of a 16-years-old teenager successful use of topical 5% Minoxidil twice a day to treat an eyebrow patchy [FIGURE 1], hair growth has been recovered into 4 months [FIGURE 2].

Anti-inflammatory effect of Minoxidil, downregulating IL-1 cytokine⁶ may play a significant role in mild AA cases. Our case can be an open door to future trials and essays applying Minoxidil under AA treatment.

REFERENCES

- 1. Farhangian ME, McMichael Al, Huang KE, Feldman SR. Treatment of Alopecia Areata in the United States: A Retrospective Cross-Sectional Study. J Drugs Dermatol. 2015;14:1012-4.
- 2. Trüeb RM, Dias MFRG. Alopecia Areata: a Comprehensive Review of Pathogenesis and Management. Clin Rev Allergy Immunol. 2018;54:68-87.
- 3. Sung CT, Juhasz ML, Choi FD, Mesinkovska NA. The Efficacy of Topical Minoxidil for Non-Scarring Alopecia: A Systematic Review. J Drugs Dermatol. 2019;18:155-160.

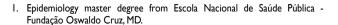

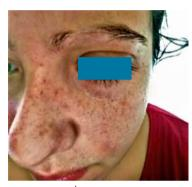

Figure Nº I. Área de alopecia de las cejas.

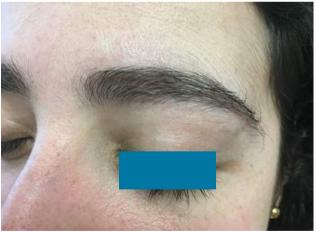

Figure N° 2. Minoxidil twice a day to treat an eyebrow patchy, hair growth has been recovered into 4 months.

- 4. Wang W, Gegentana, Tonglaga, Bagenna, Li Y. Treatment of alopecia areata with nonablative fractional laser combined with topical Minoxidil. J Cosmet Dermatol. 2019; 18:1009-1013.
- Rai AK. Minoxidil-Induced Hypertrichosis in a Child with Alopecia Areata. Indian Dermatol Online J. 2017; 8:147-148.
- Pekmezci E, Turkoğlu M, Gökalp H, Kutlubay Z. Minoxidil Downregulates Interleukin-I Alpha Gene Expression in HaCaT Cells. Int J Trichology. 2018;10:108-112.

Correspondencia: Dr. Felipe Tavares Rodríguez Email: medftr@yahoo.com.br